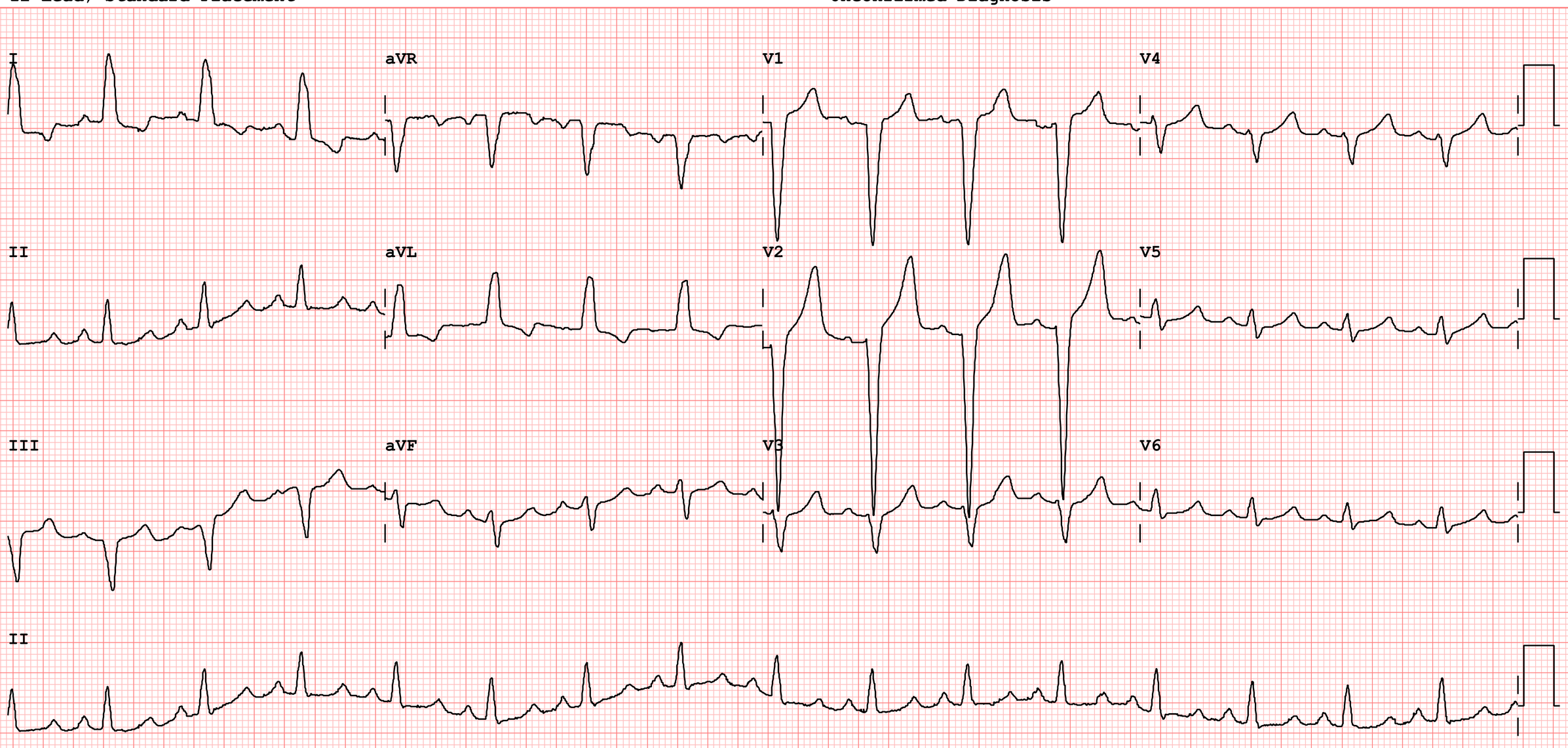
RAZIASULTHANA 21/06/2021 18:16:05

68 Years Female SRINIVASA HEART CENTRE,HNK,WGL.

Rate	95	. SINUS RHYTHM.....normal P axis, V-rate 50- 99
RR	632	. CONSIDER LEFT ATRIAL ENLARGEMENT.....wide or notched P waves
PR	163	. INCOMPLETE LEFT BUNDLE BRANCH BLOCK.....QRSd>110mS, terminal axis(-90,-1)
QRSD	119	. CONSIDER ANTERIOR INFARCT.....Q >30mS in V2-V5
QT	393	. BASELINE WANDER IN LEAD(S) V2
QTcB	494	
QTcF	458	
--AXIS--		
P	62	
QRS	-10	
T	123	

- ABNORMAL ECG -

12 Lead; Standard Placement Unconfirmed Diagnosis



Device: Speed: 25 mm/sec Limb: 10 mm/mV Chest: 10.0 mm/mV F 60~ 0.15-150 Hz 100B CL P?